Maxillary Transverse Deficiency

16 years old



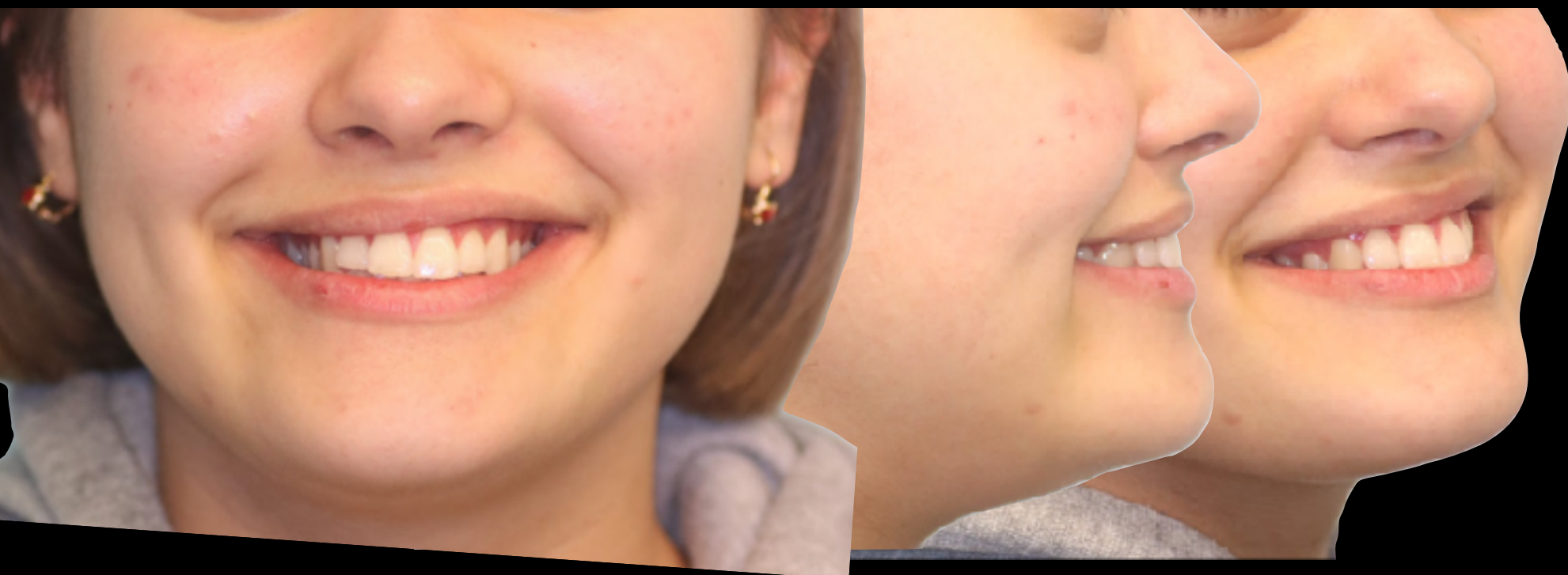

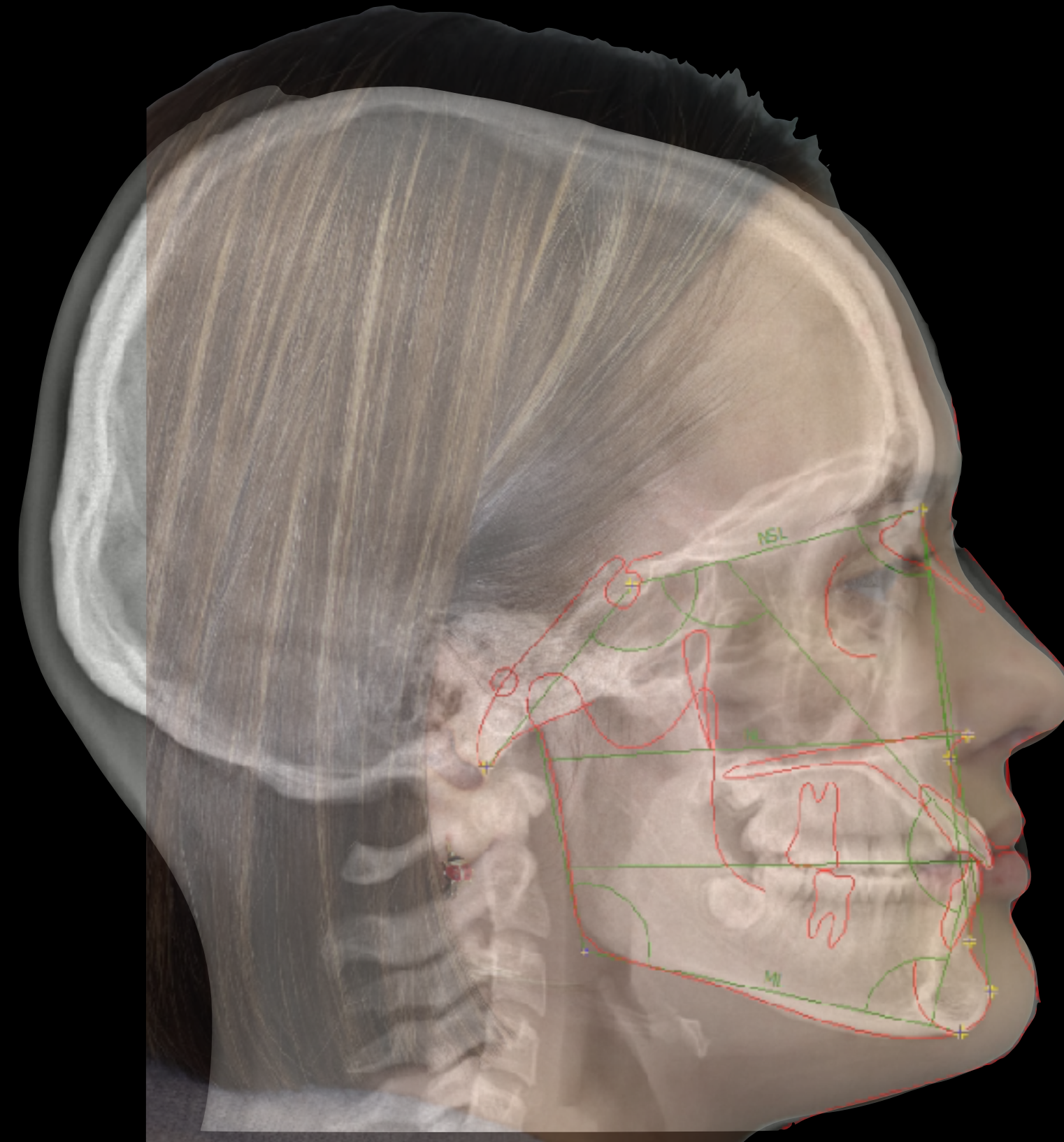

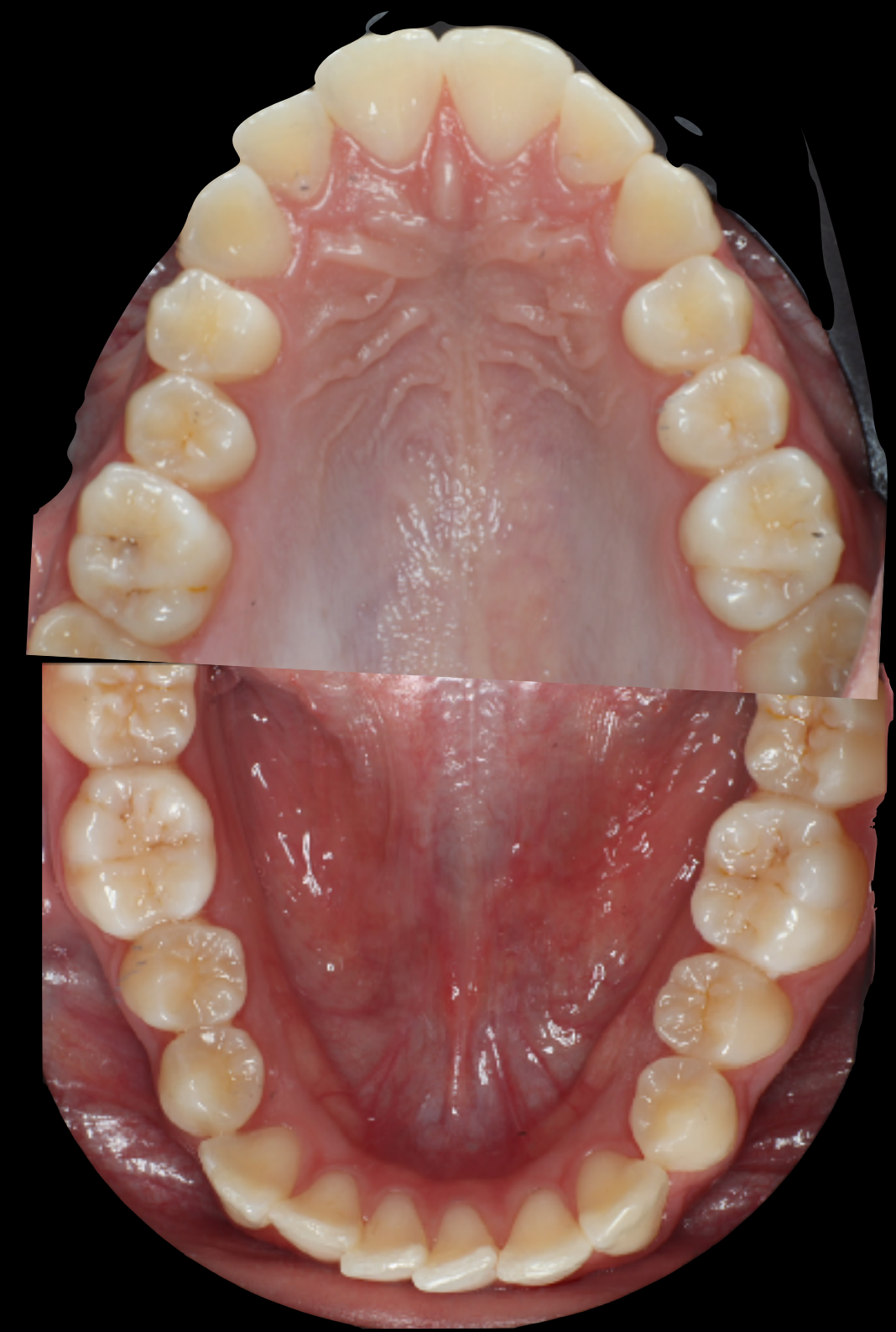

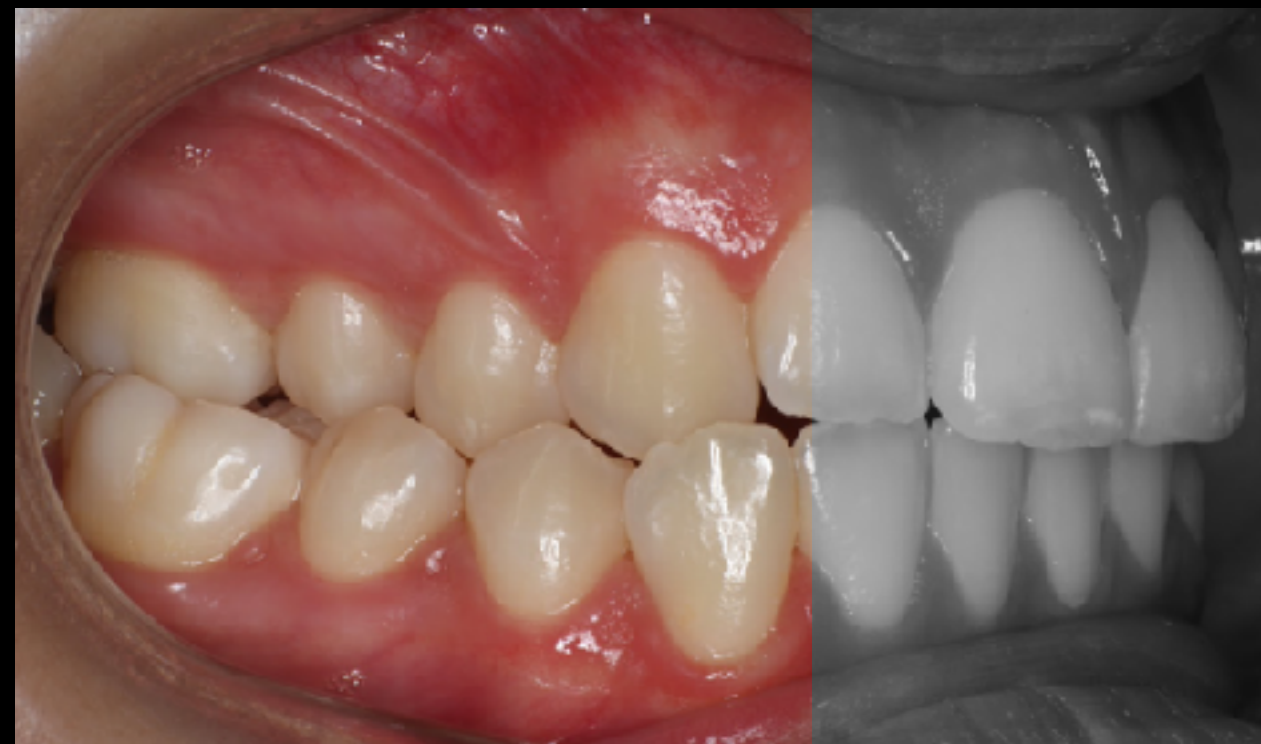

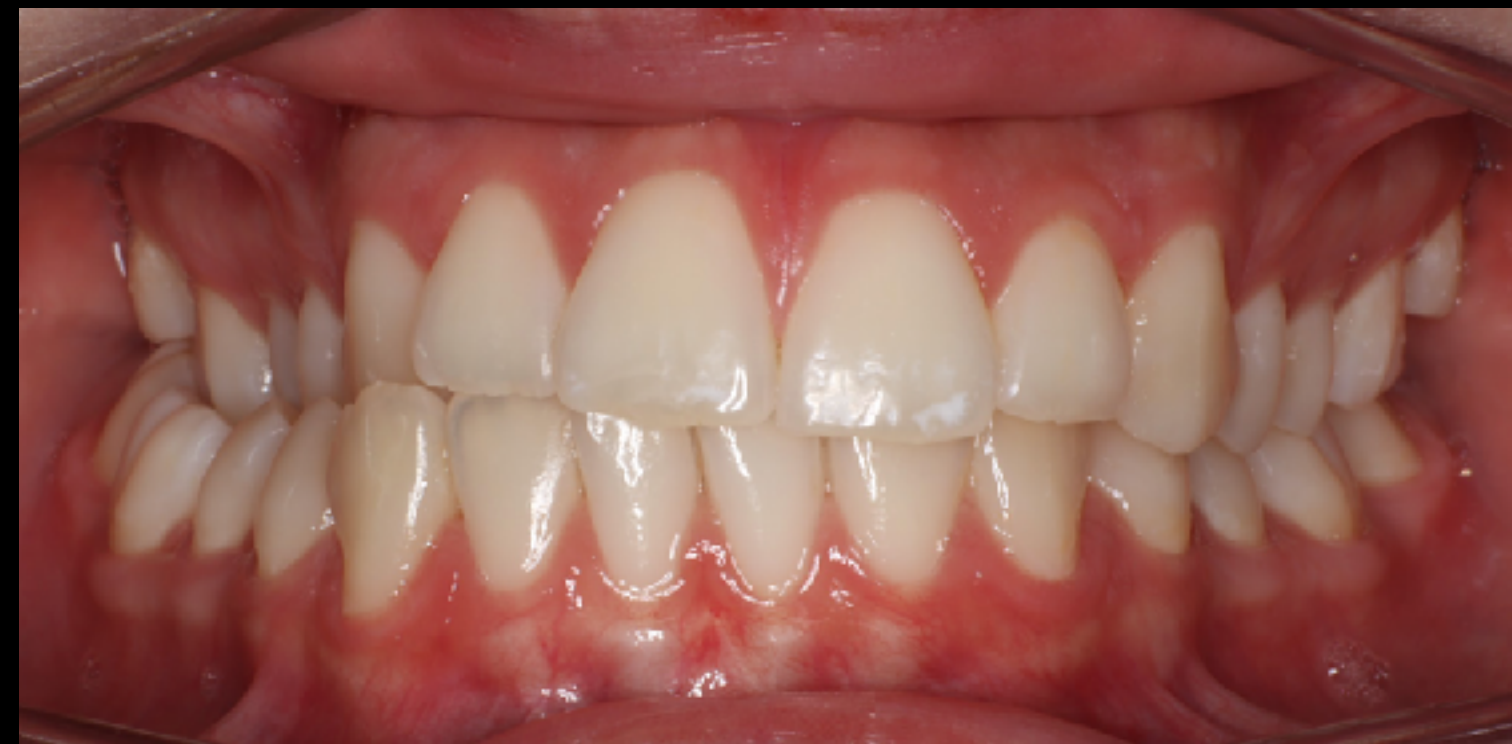

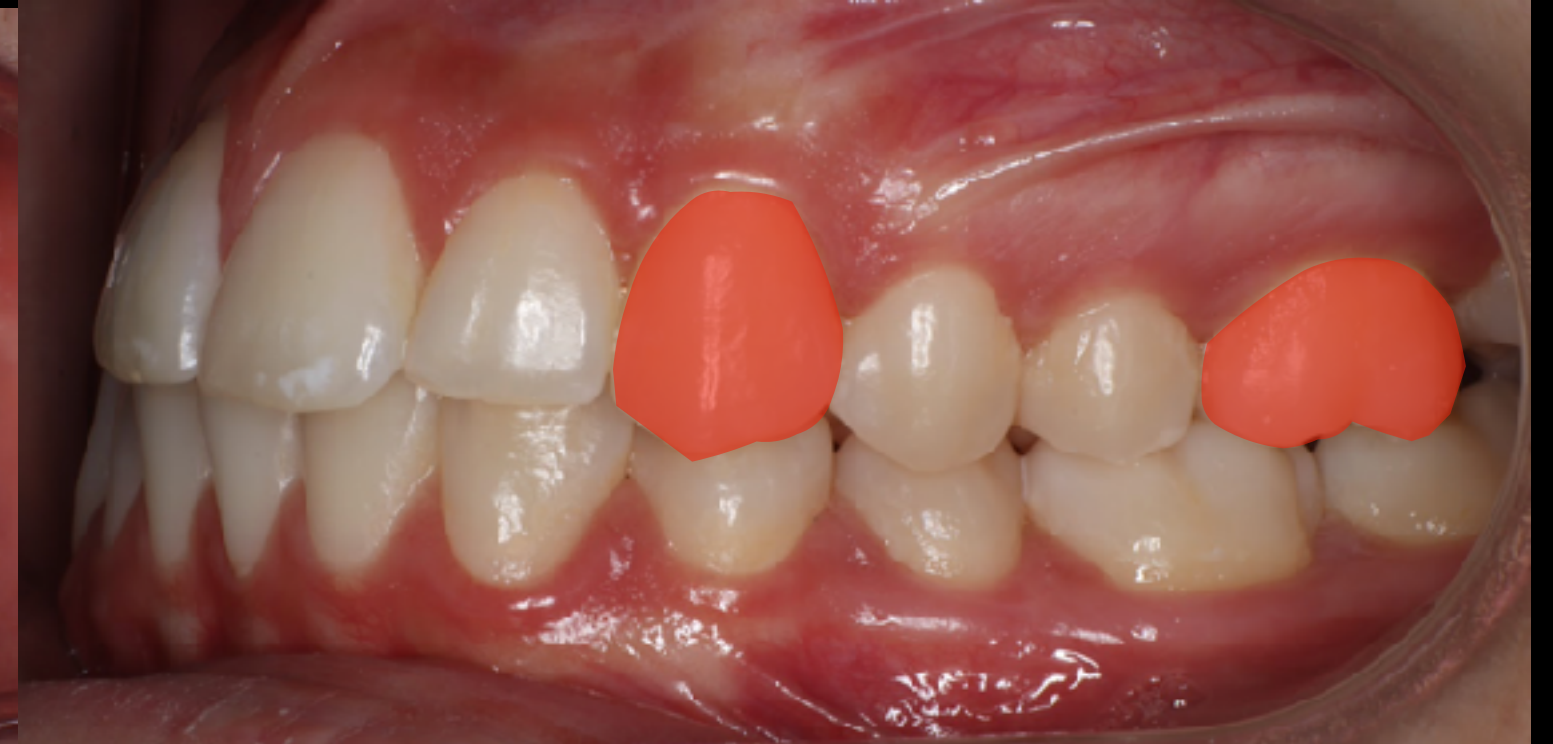

Rebecca

16 years old

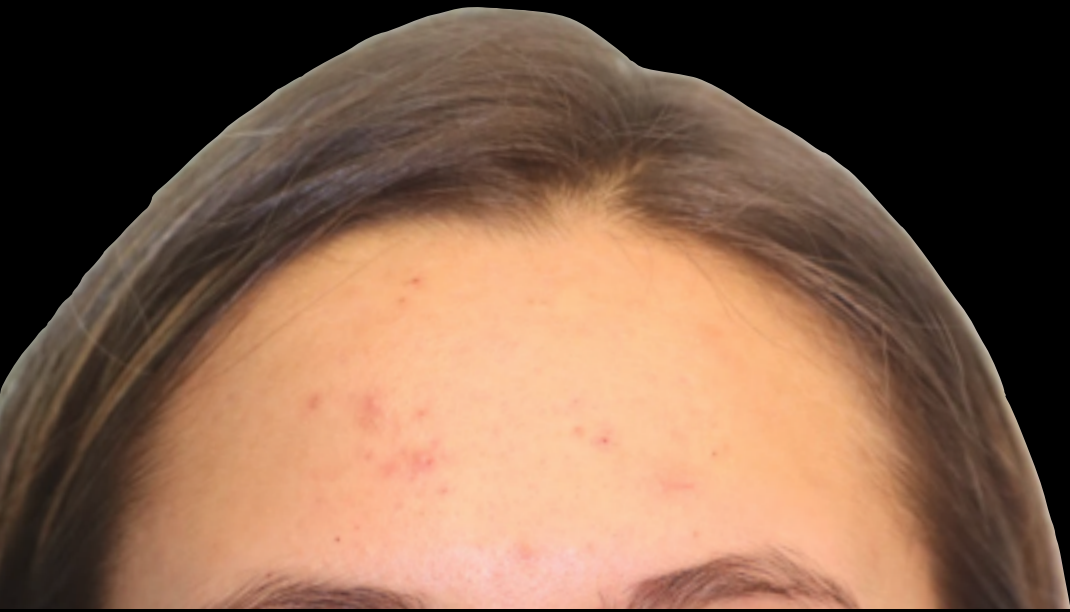

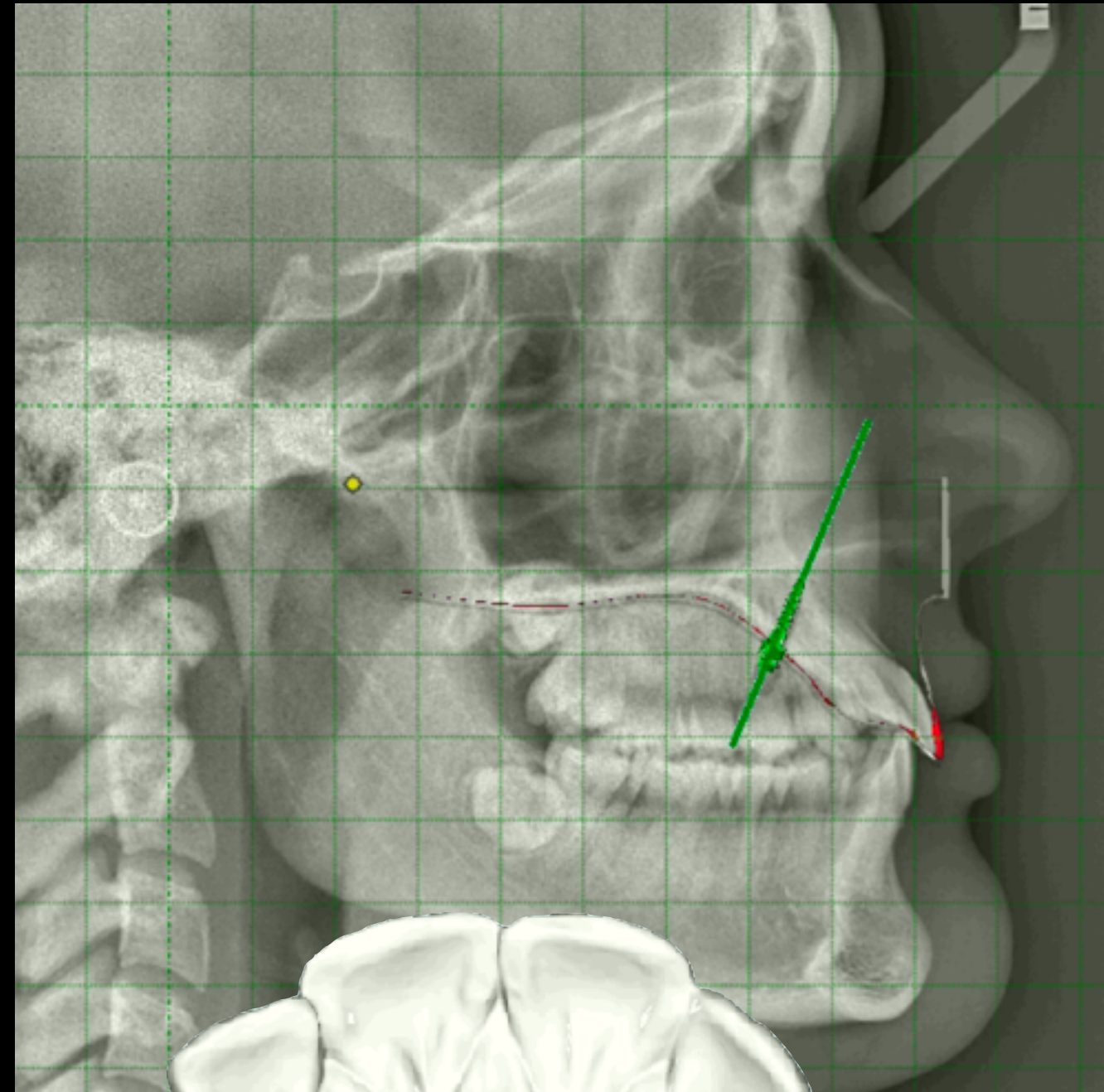

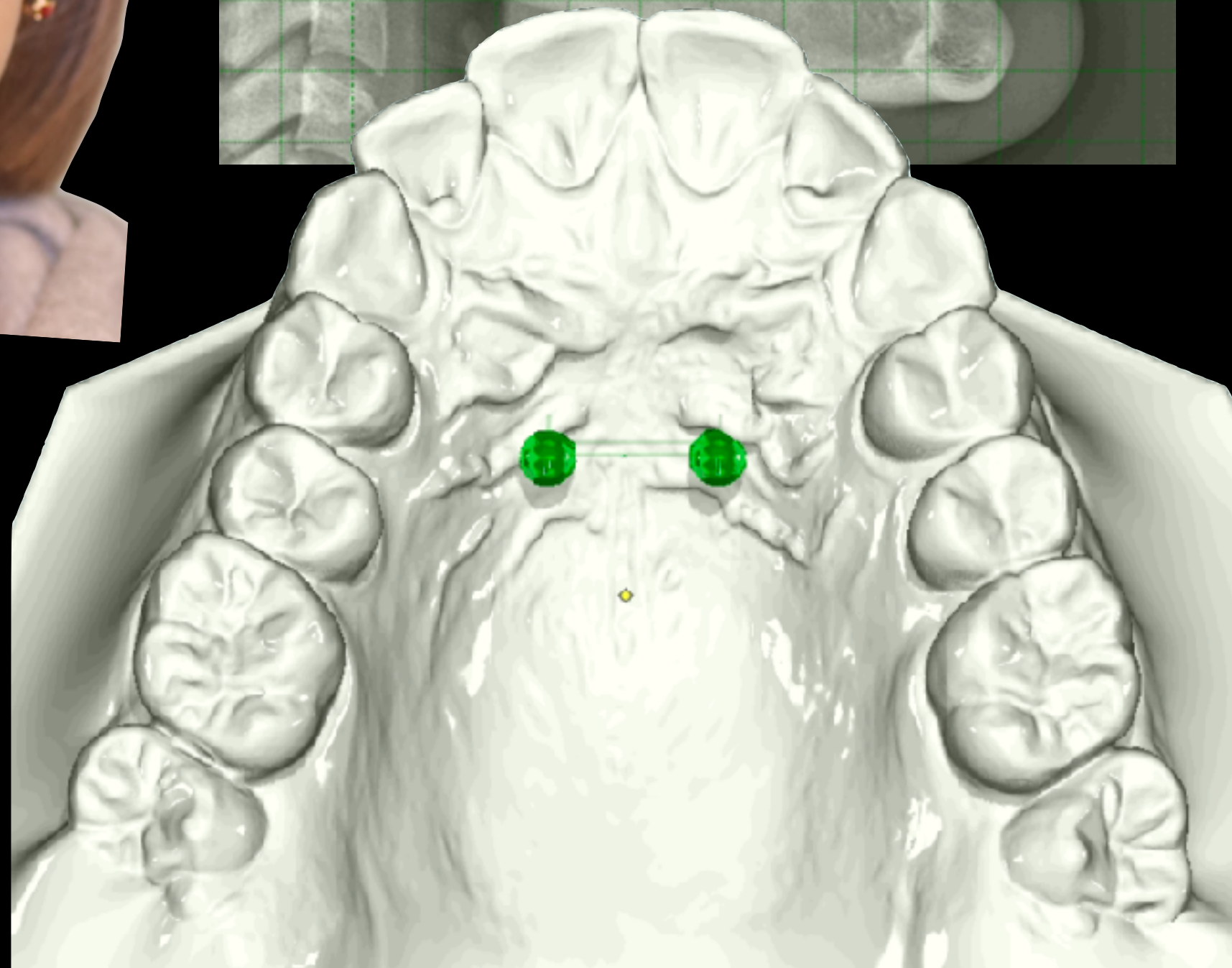

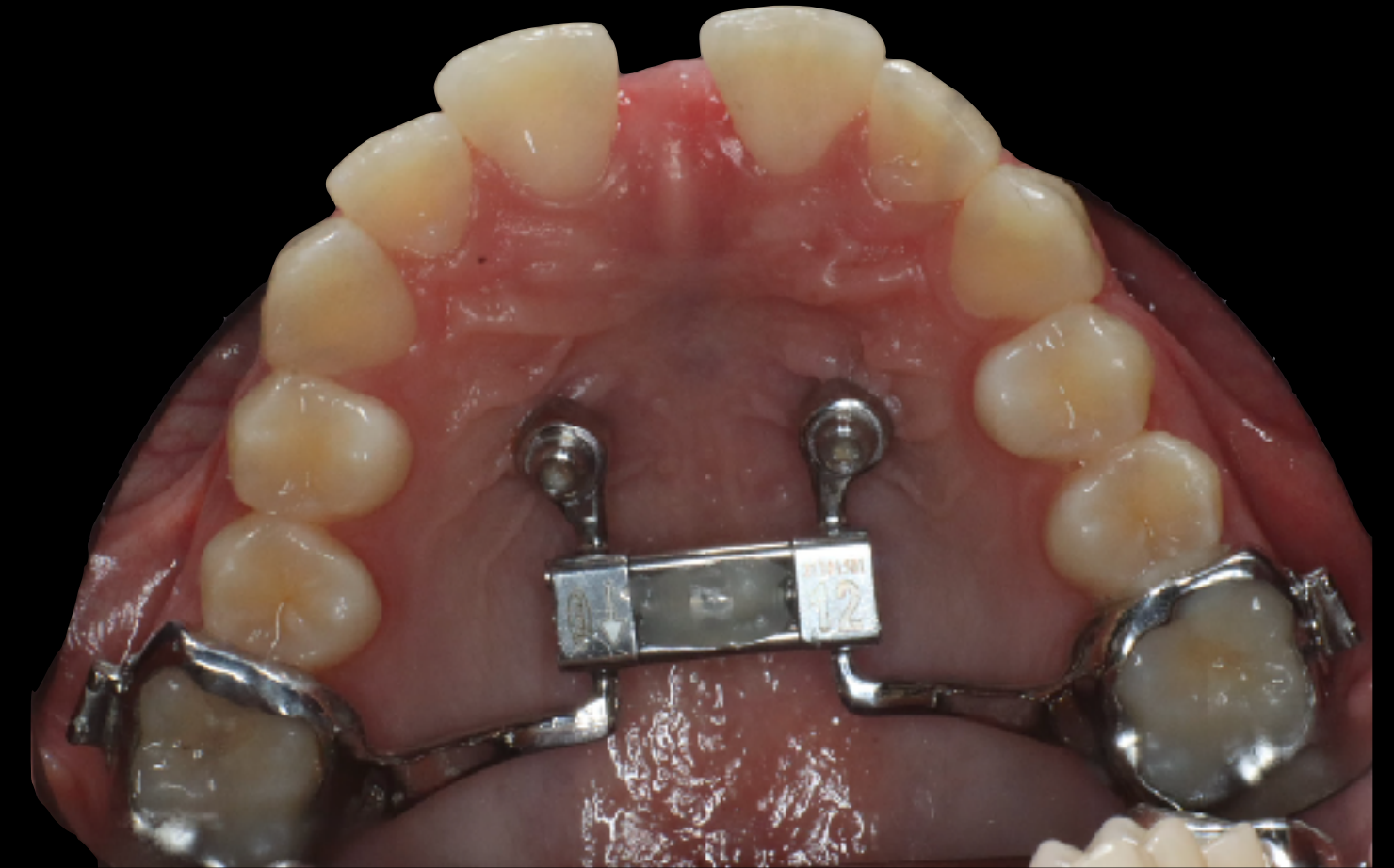

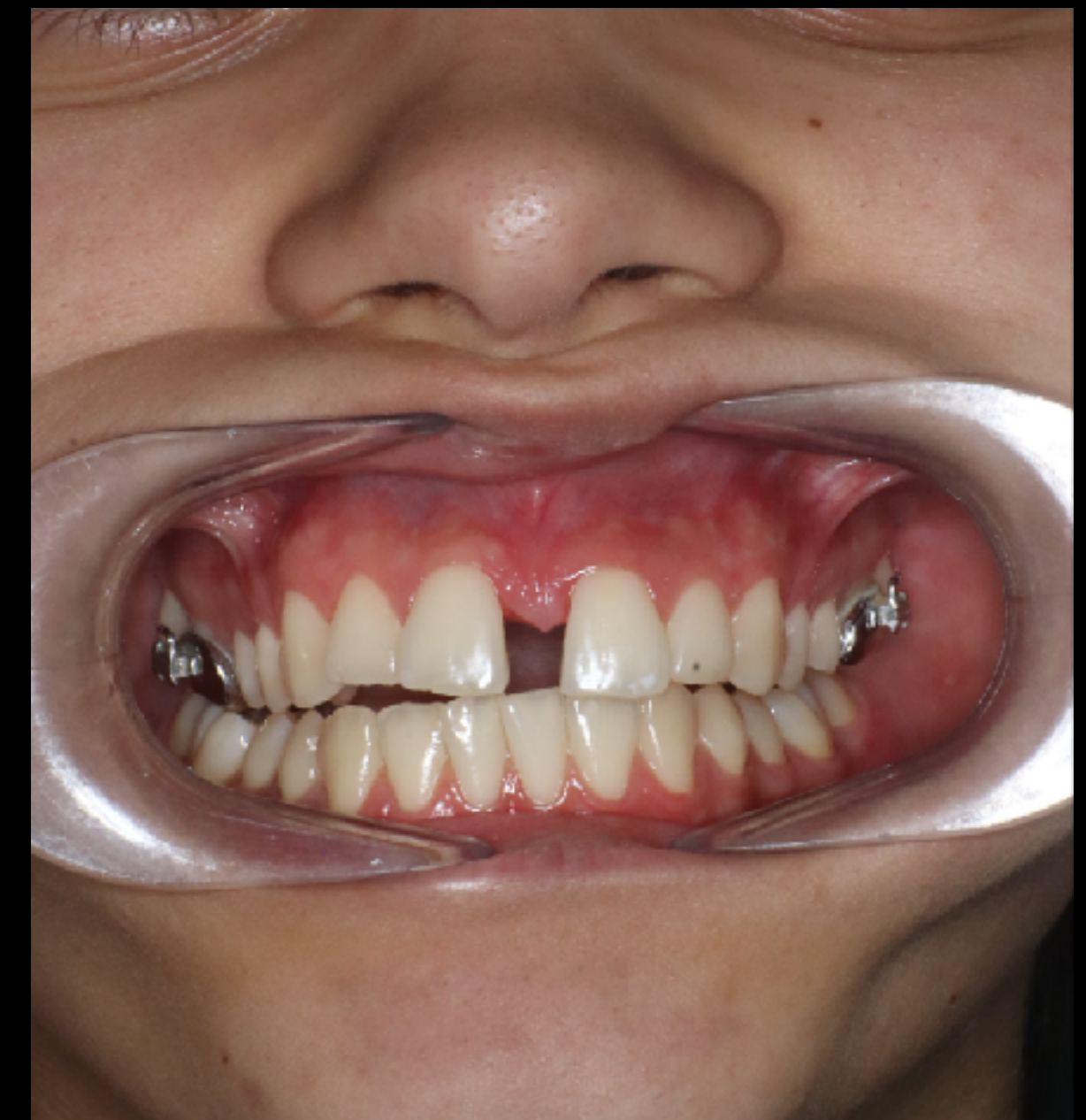

Rebecca



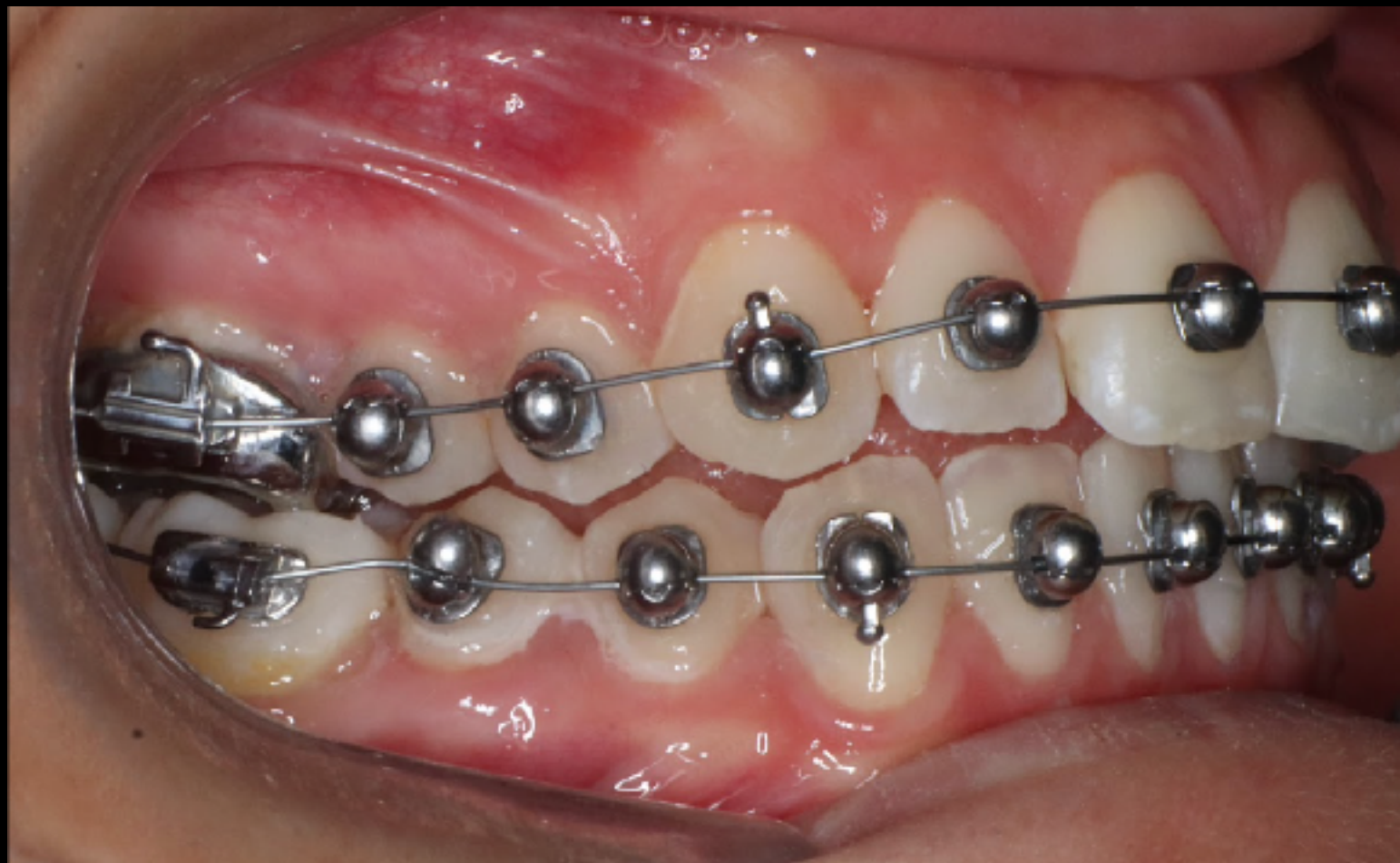

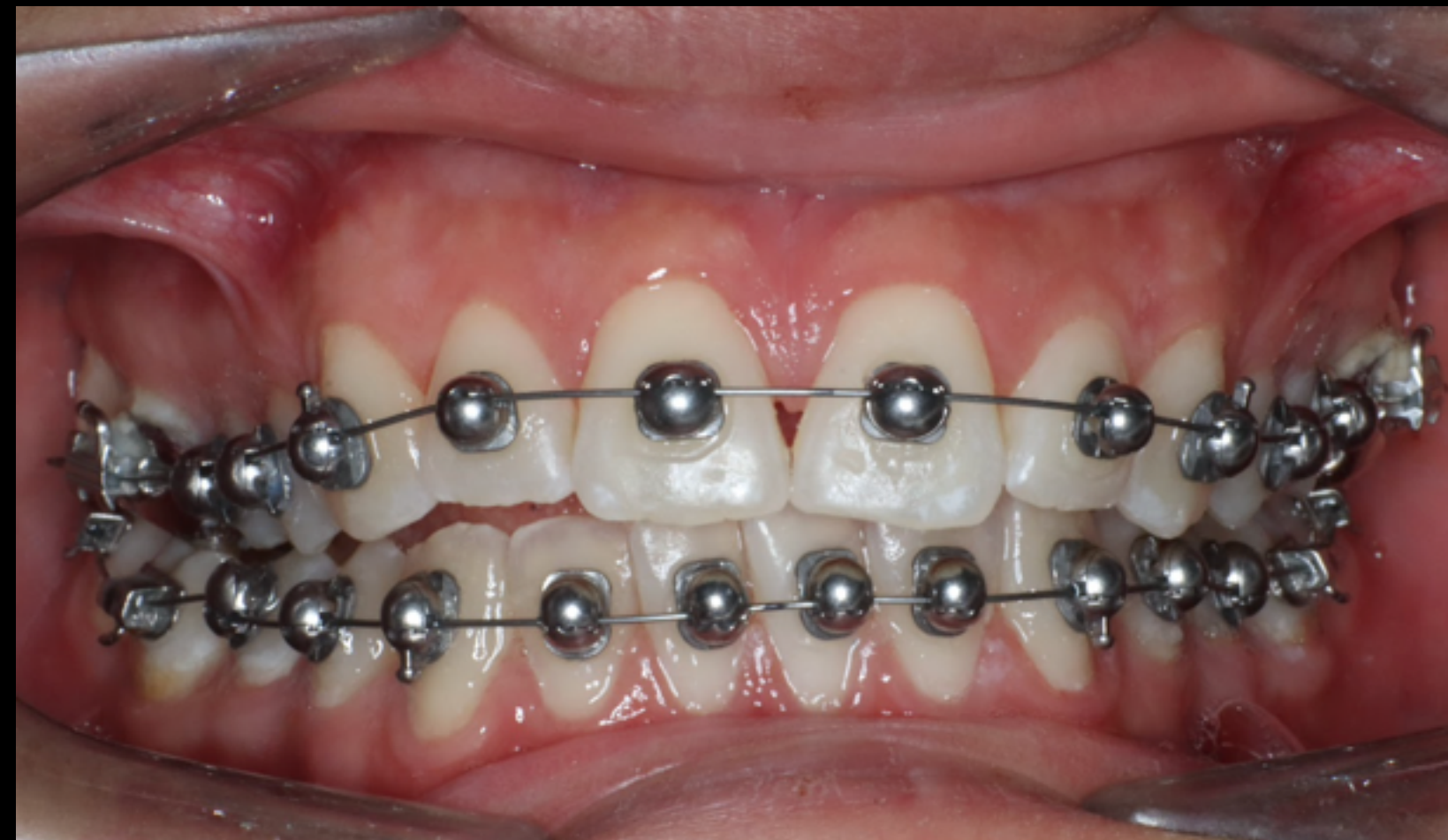

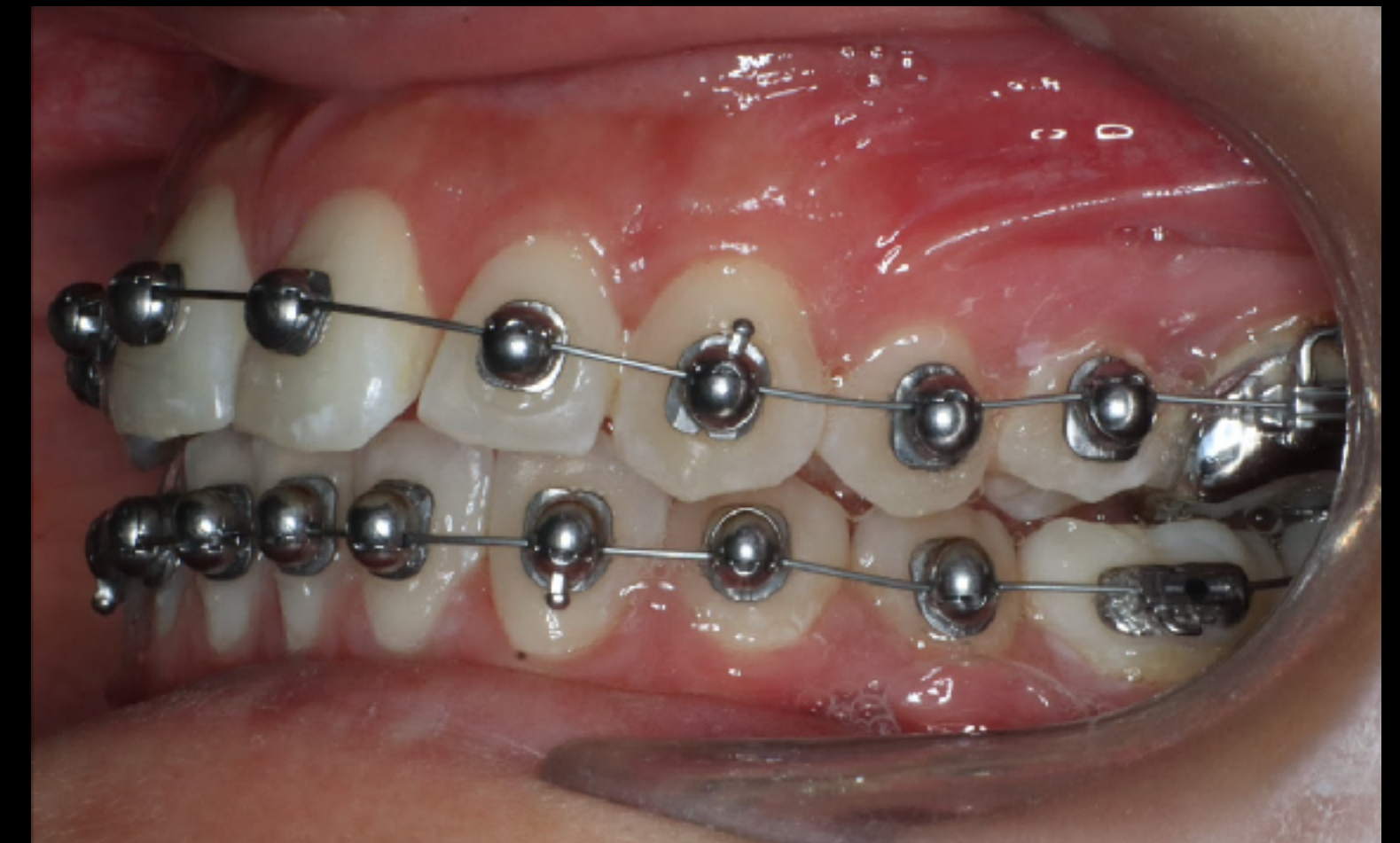

Round NiTi





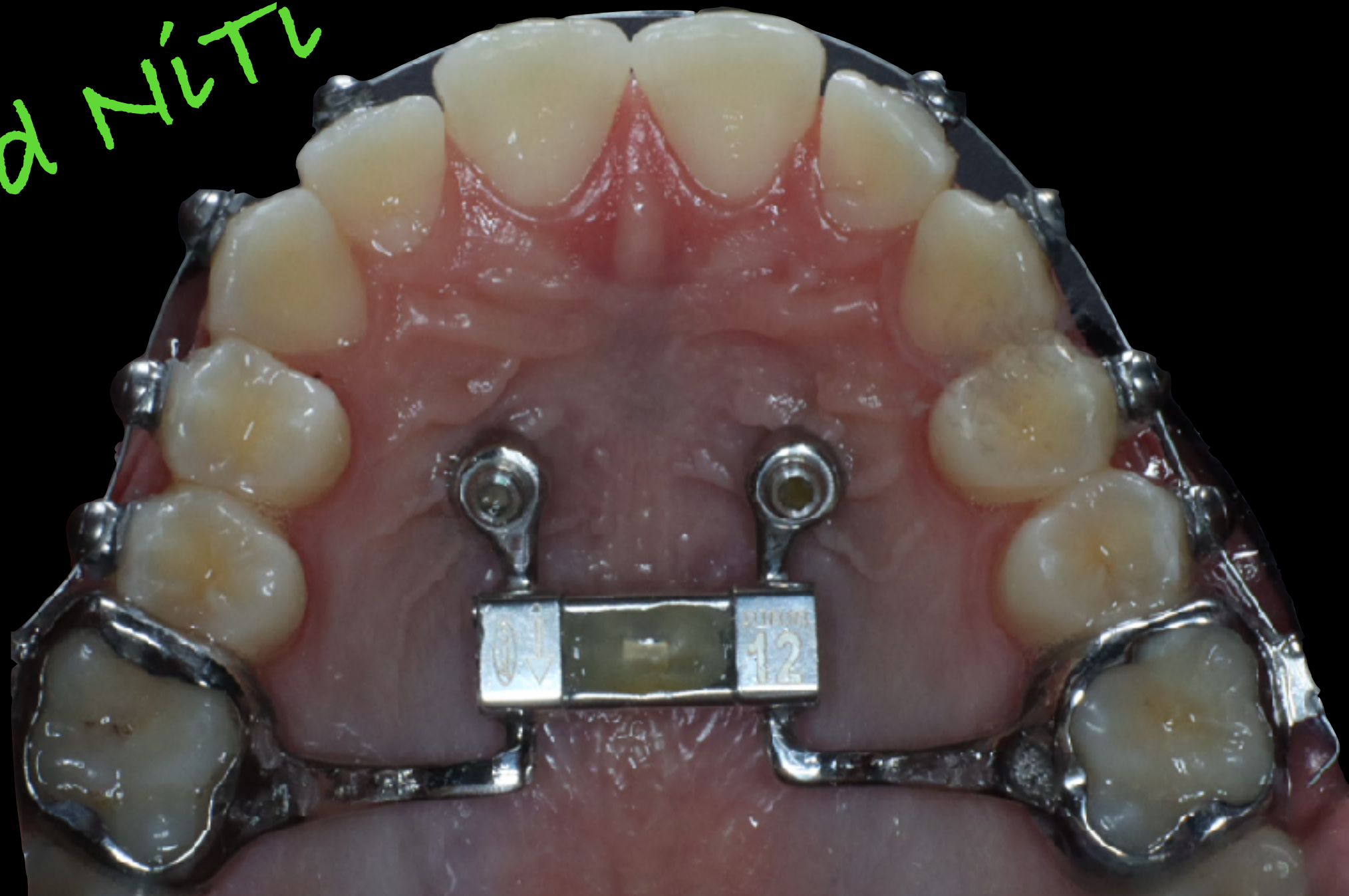

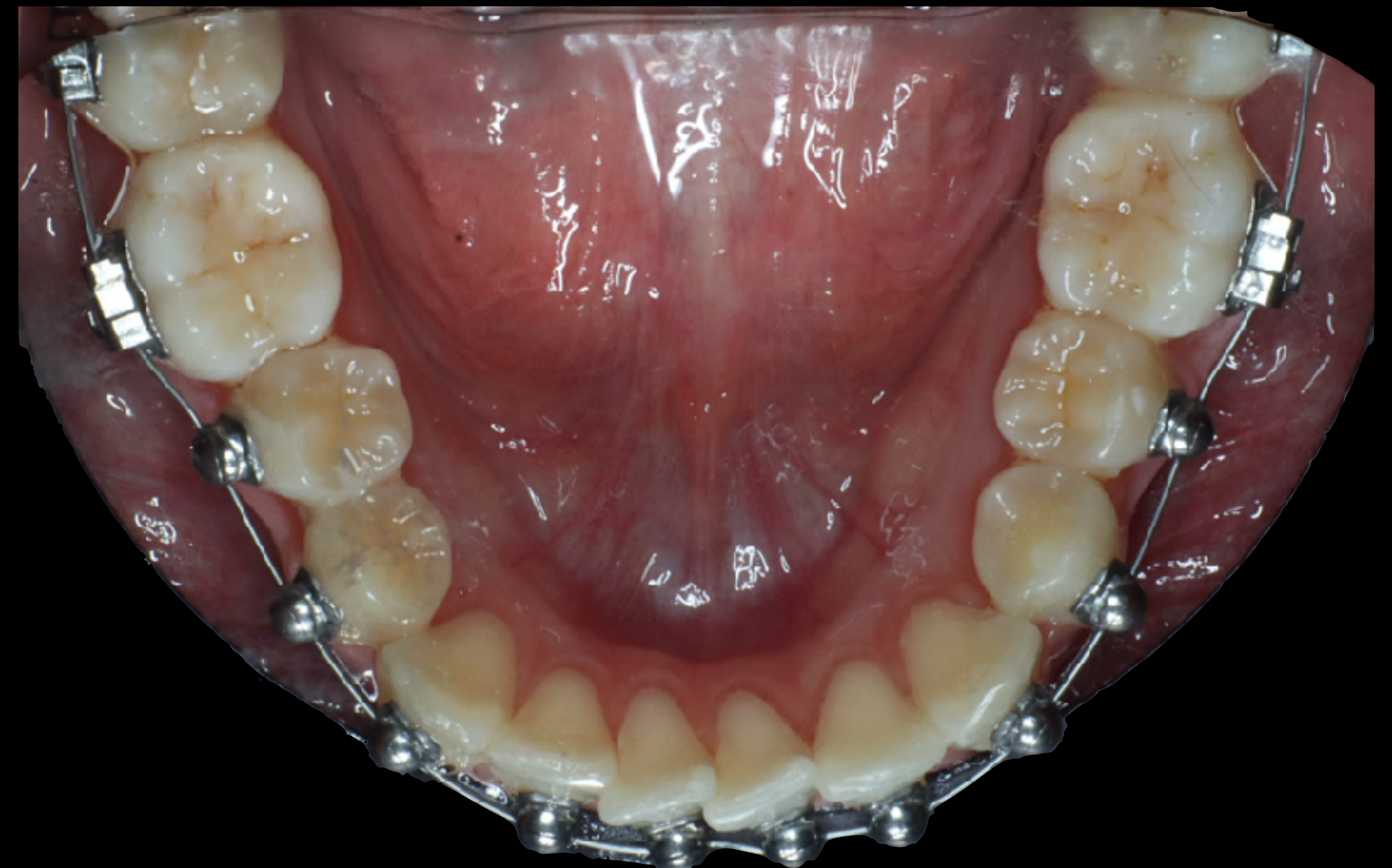

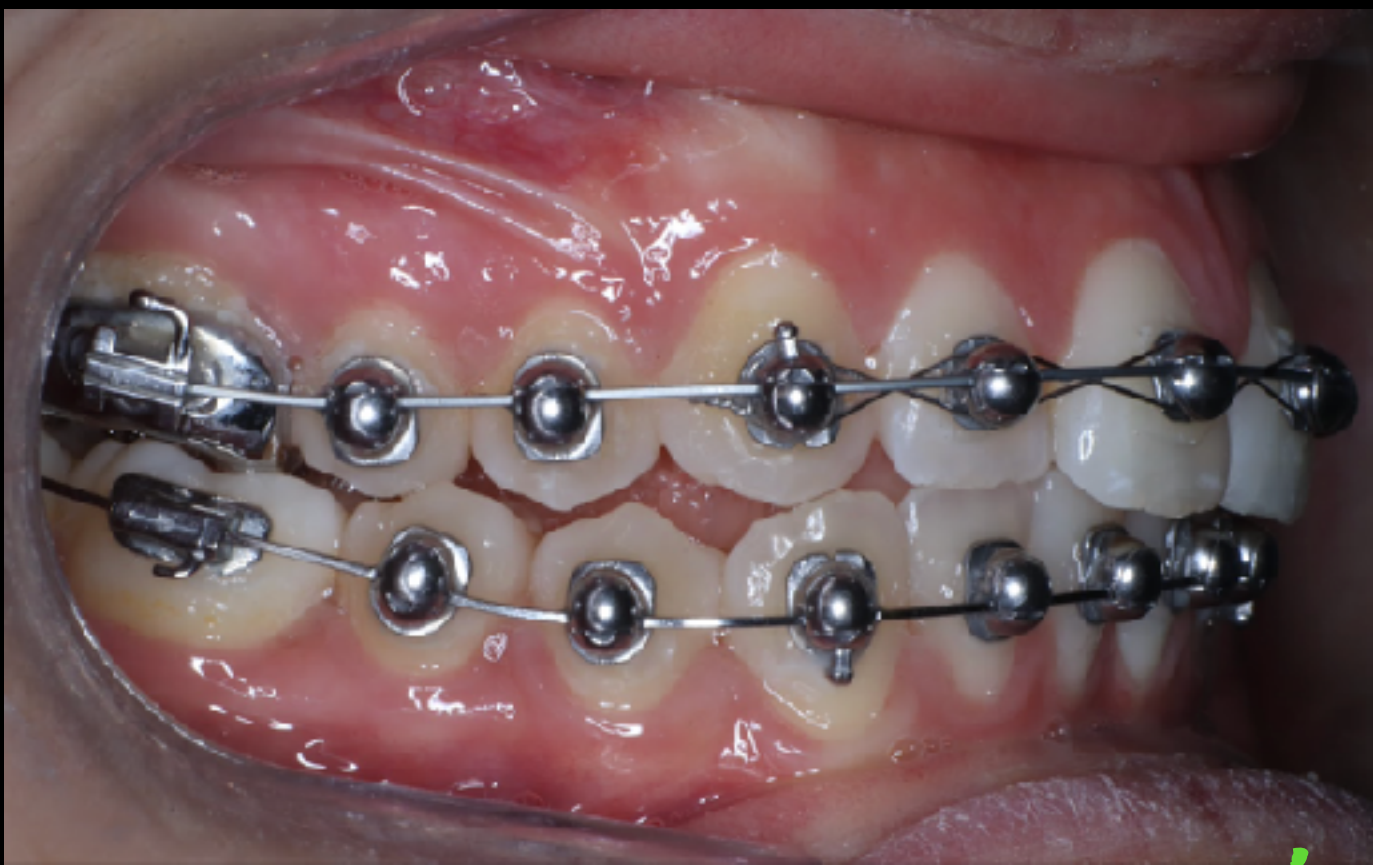

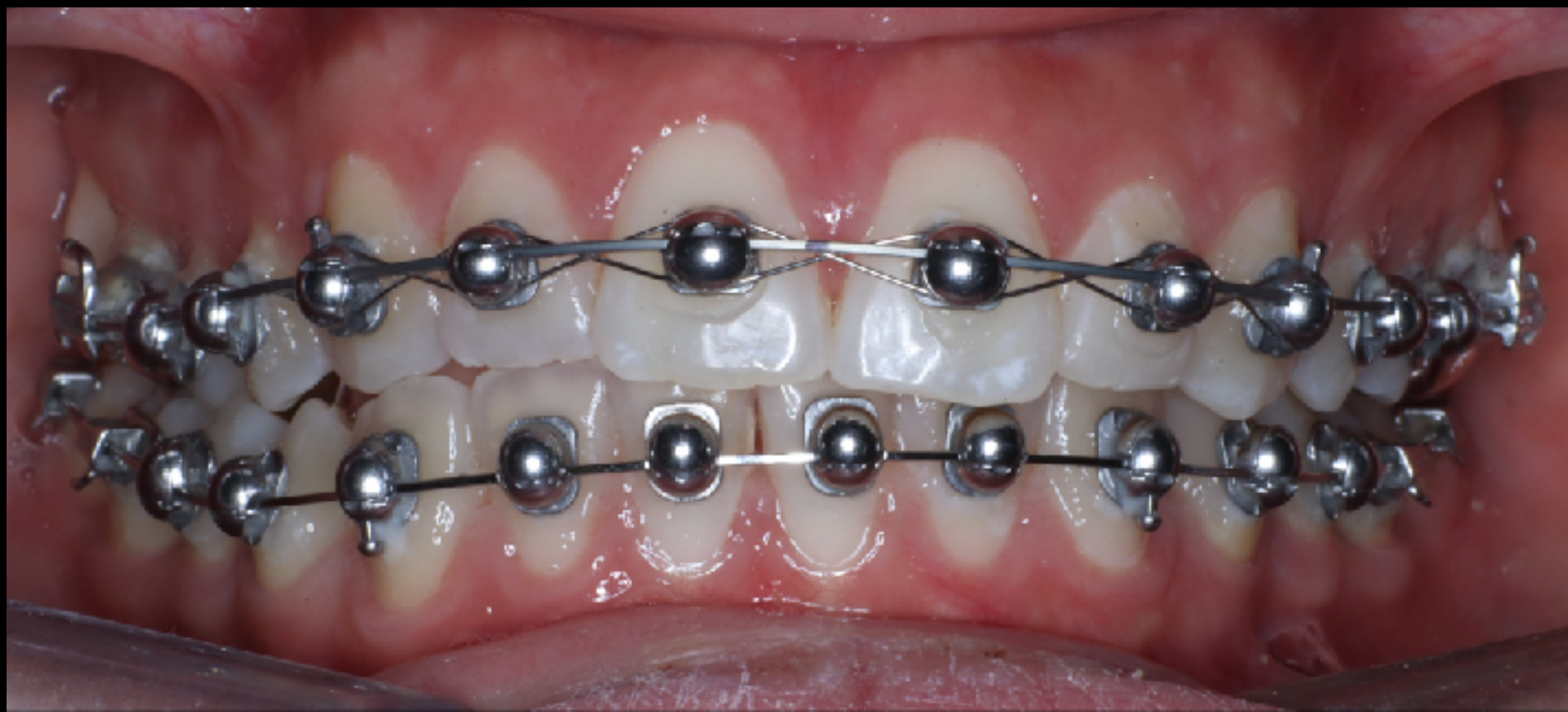

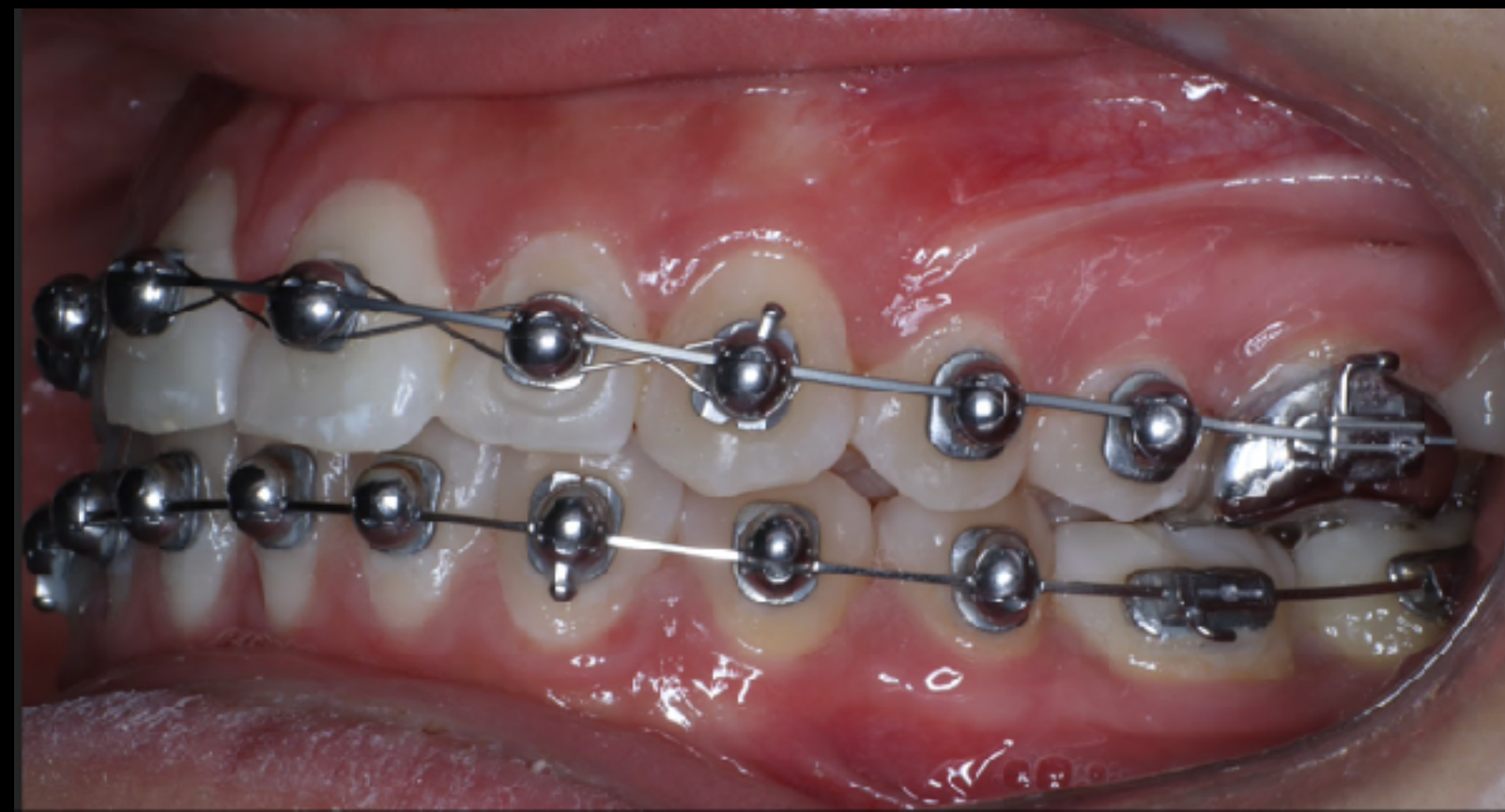

Rectangular NiTi







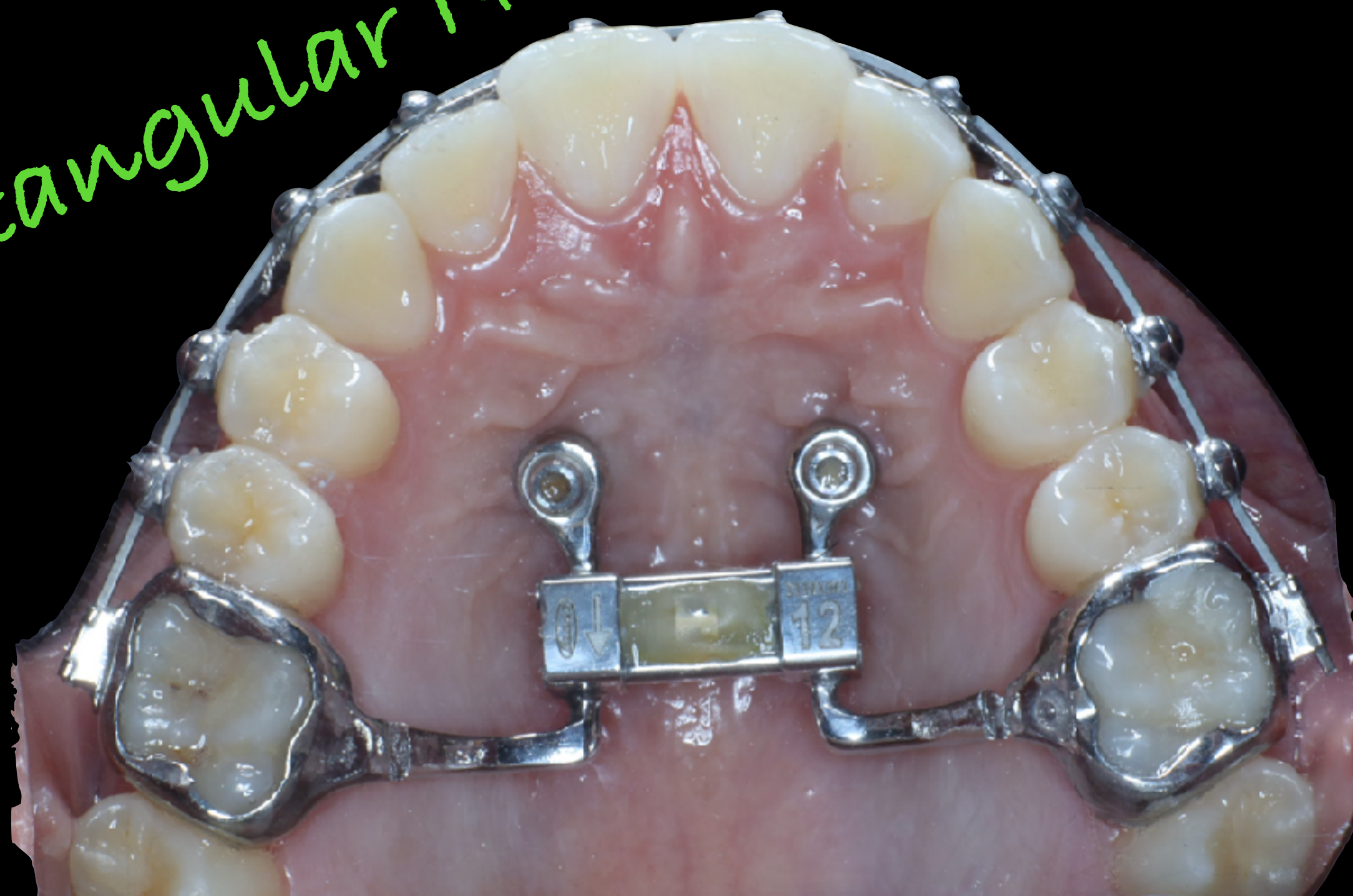

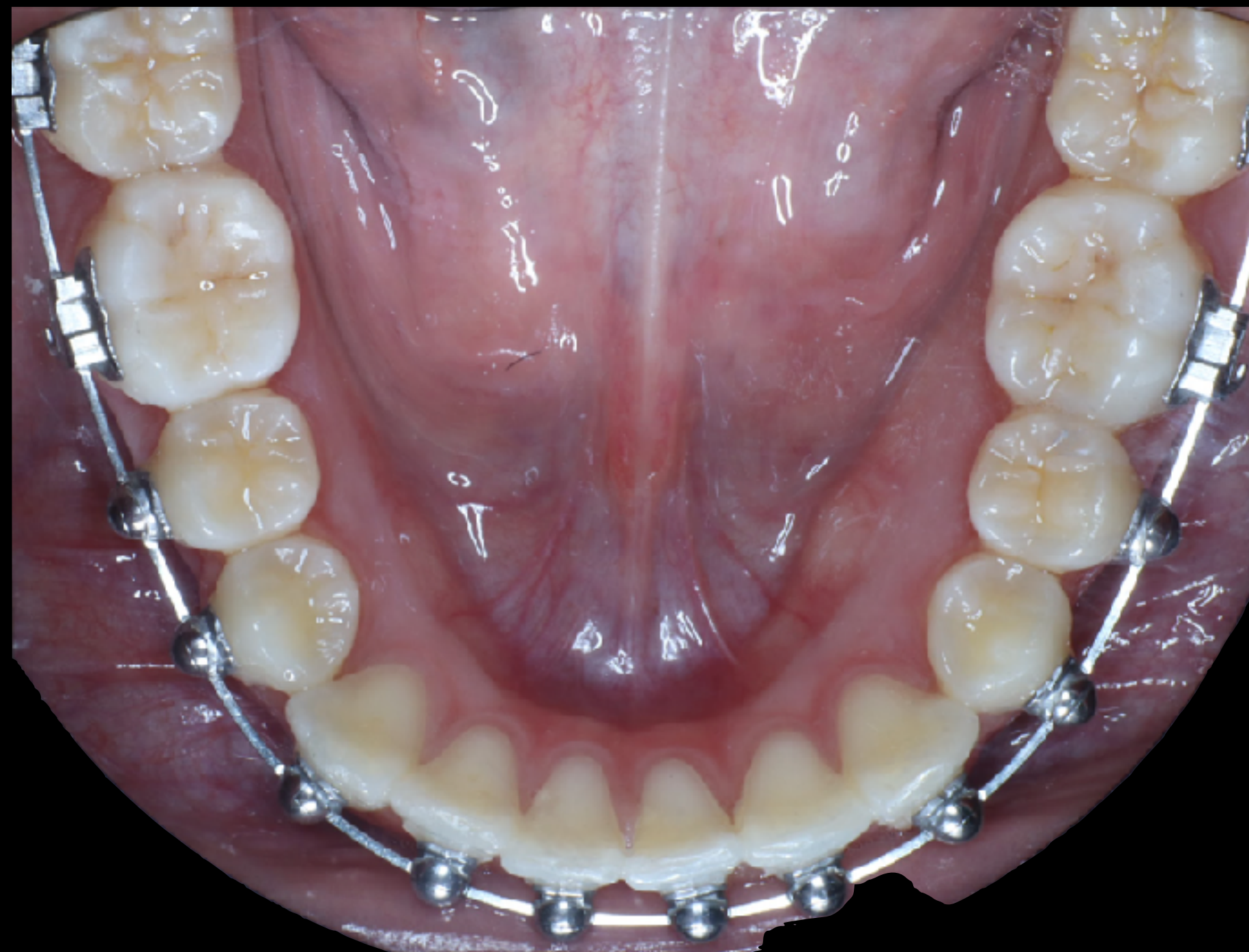

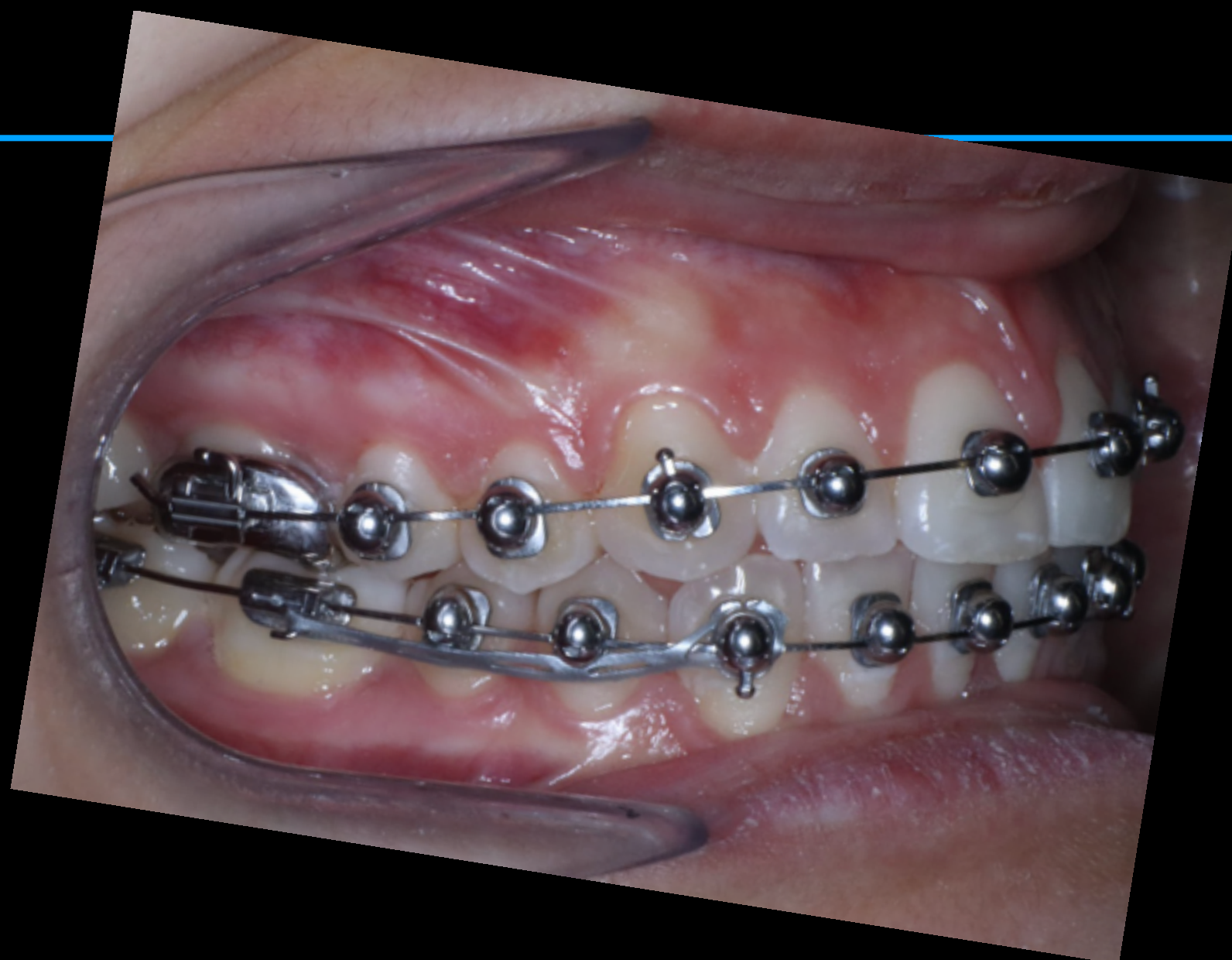

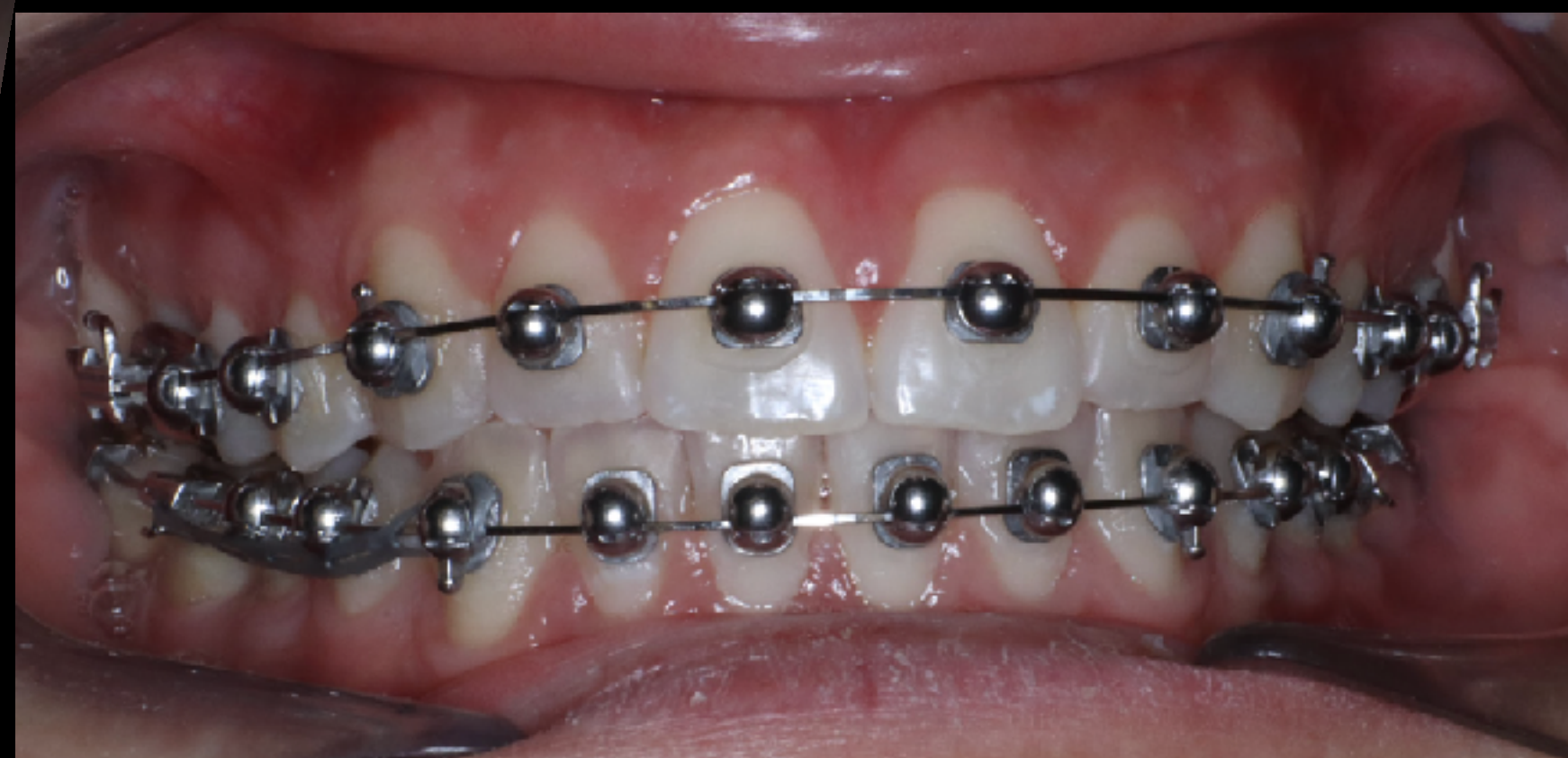

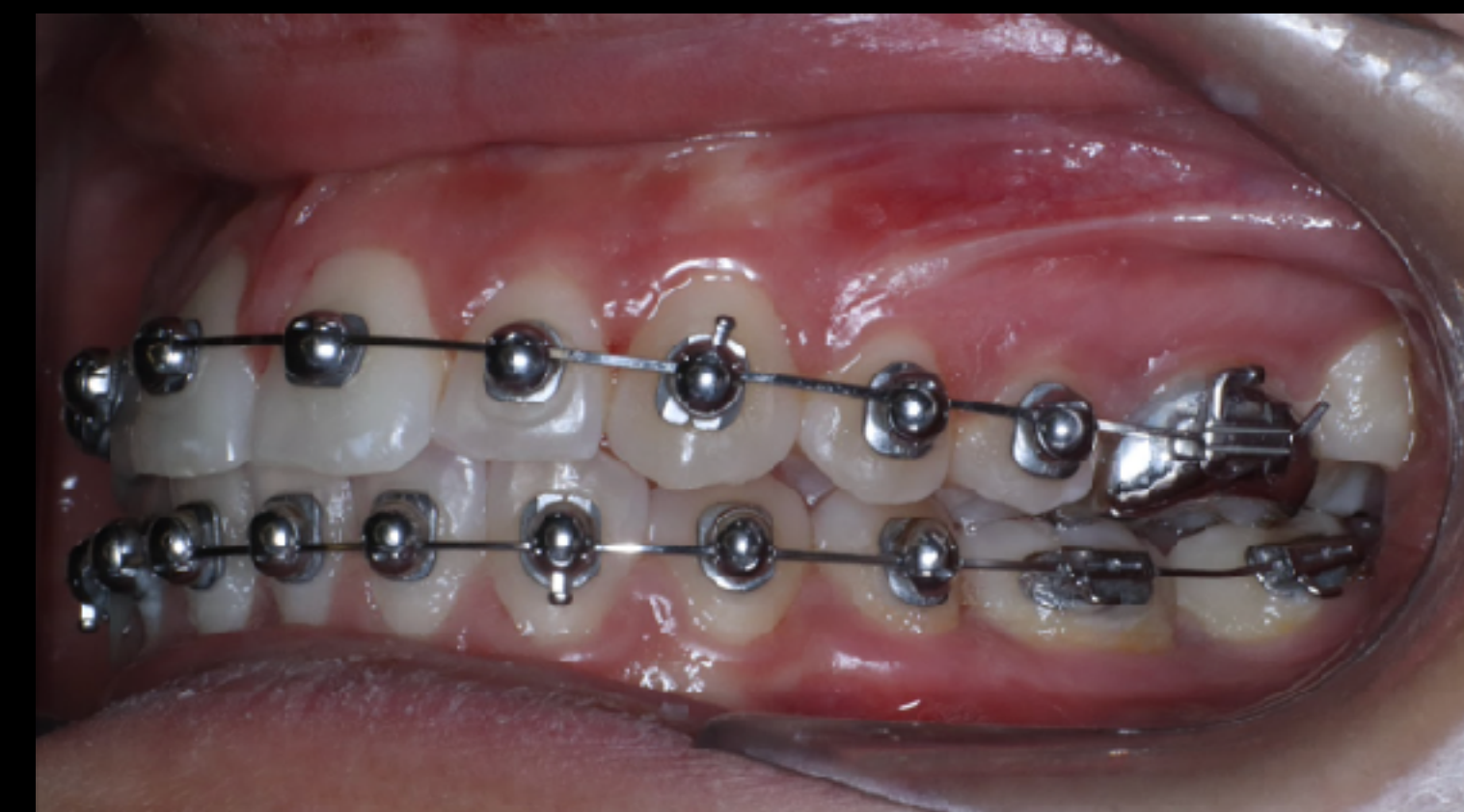

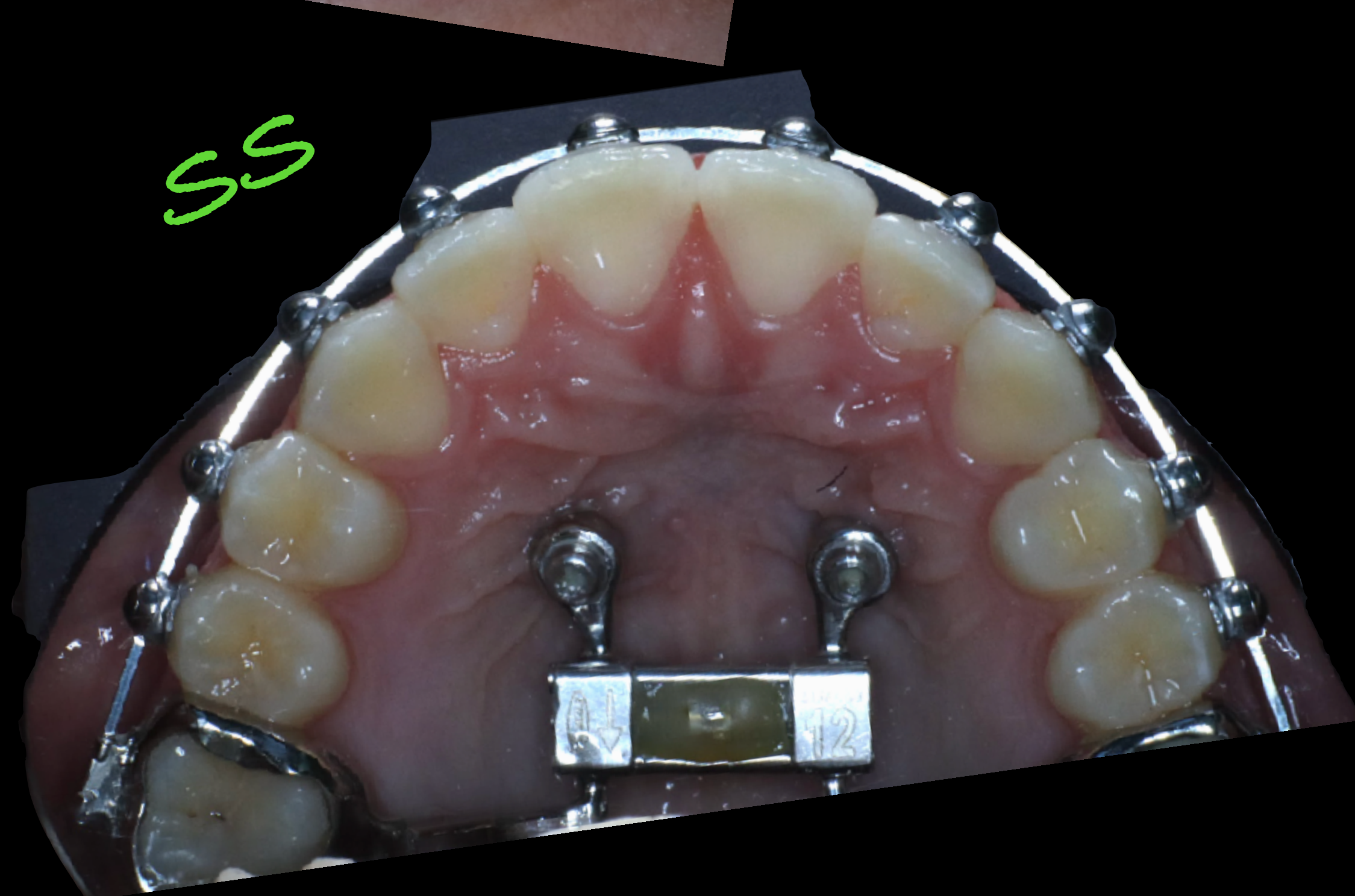

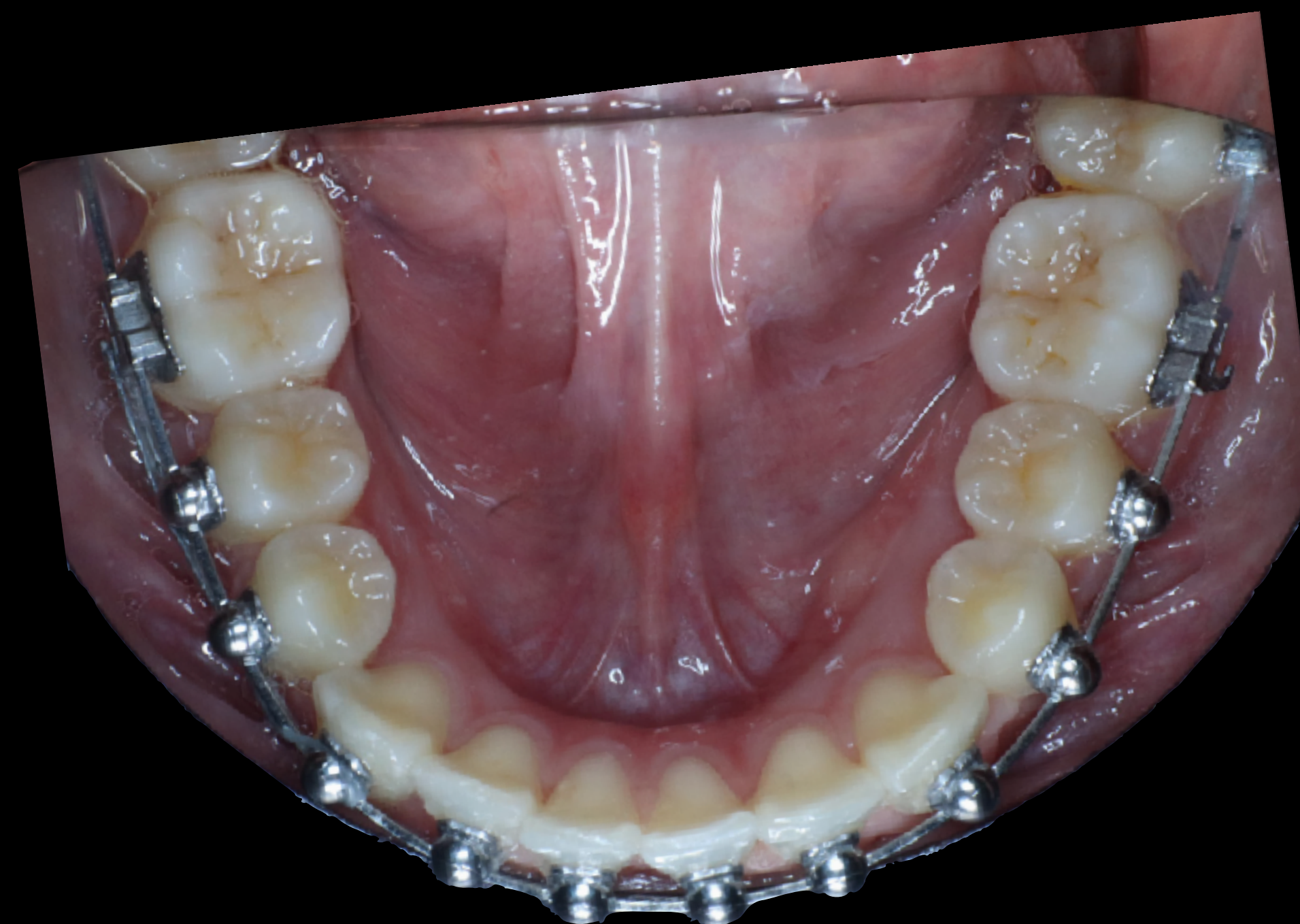

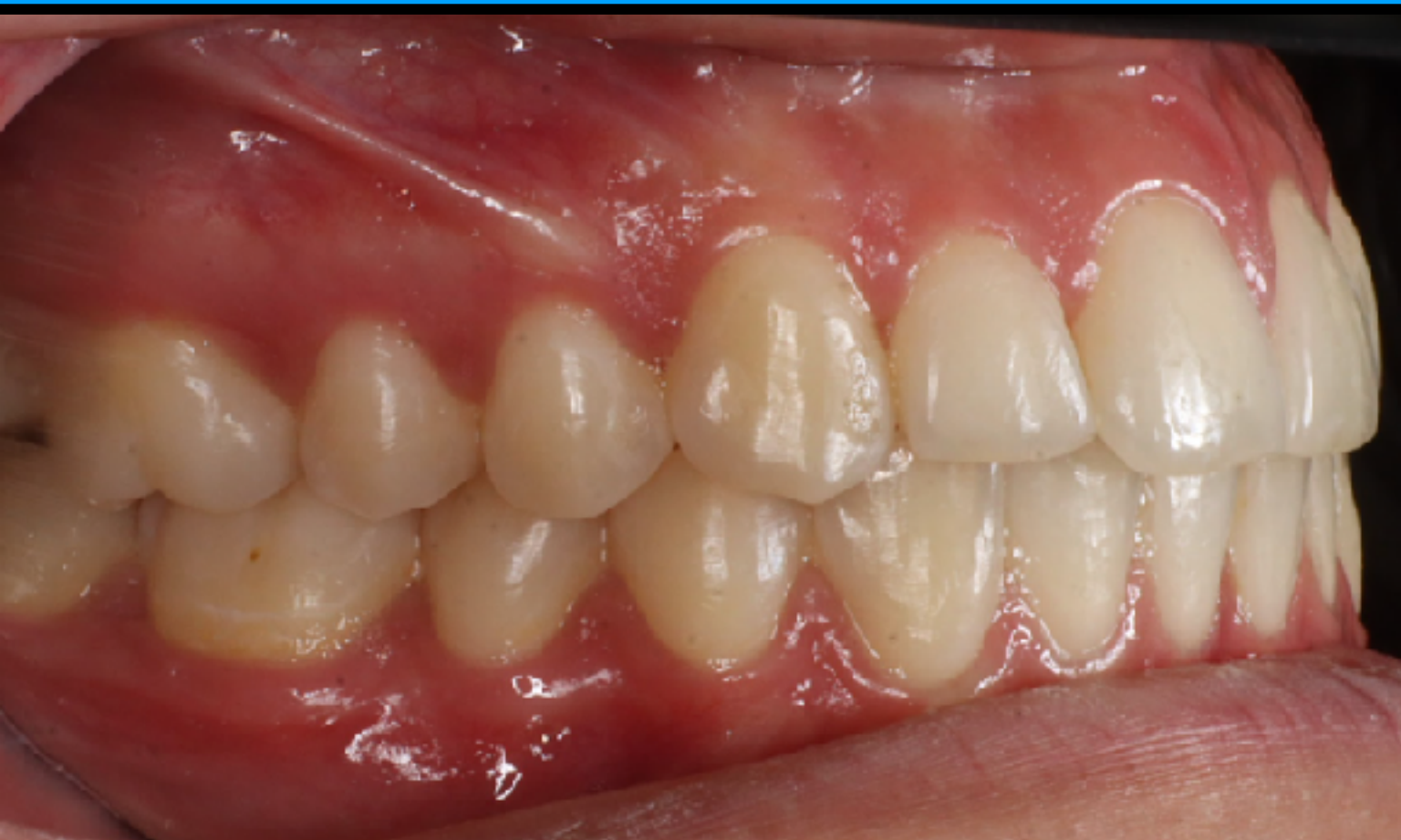

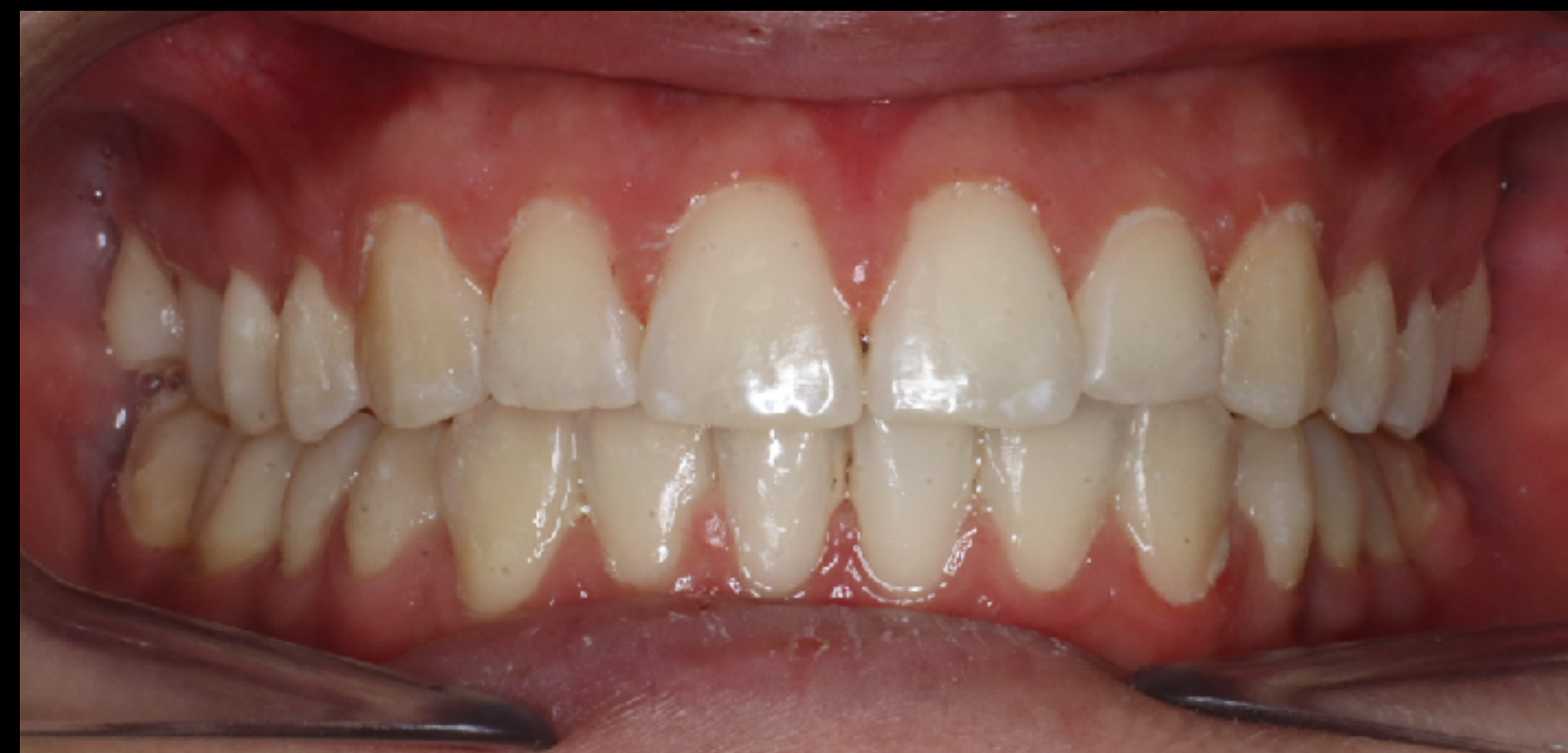

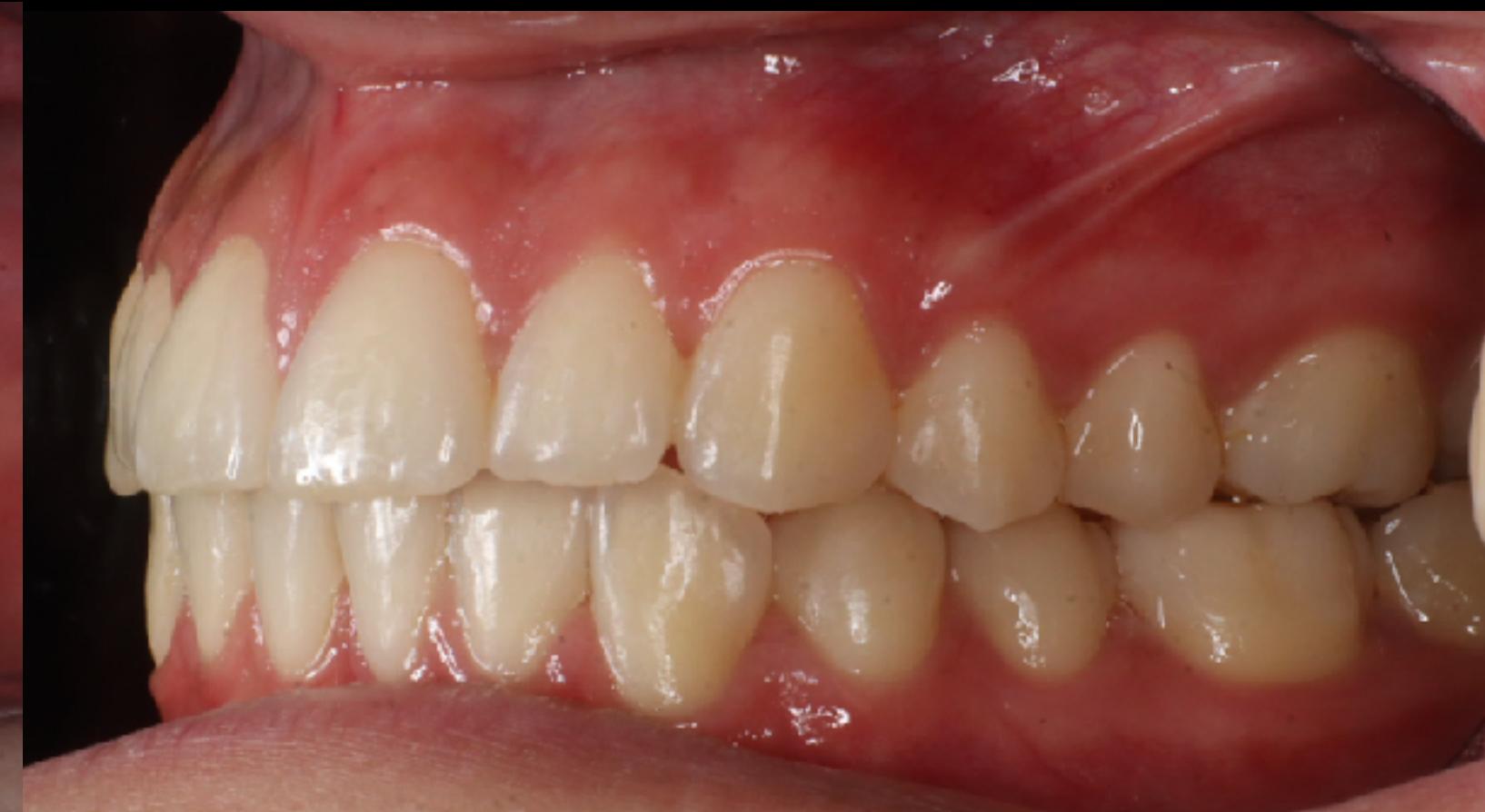

Final

